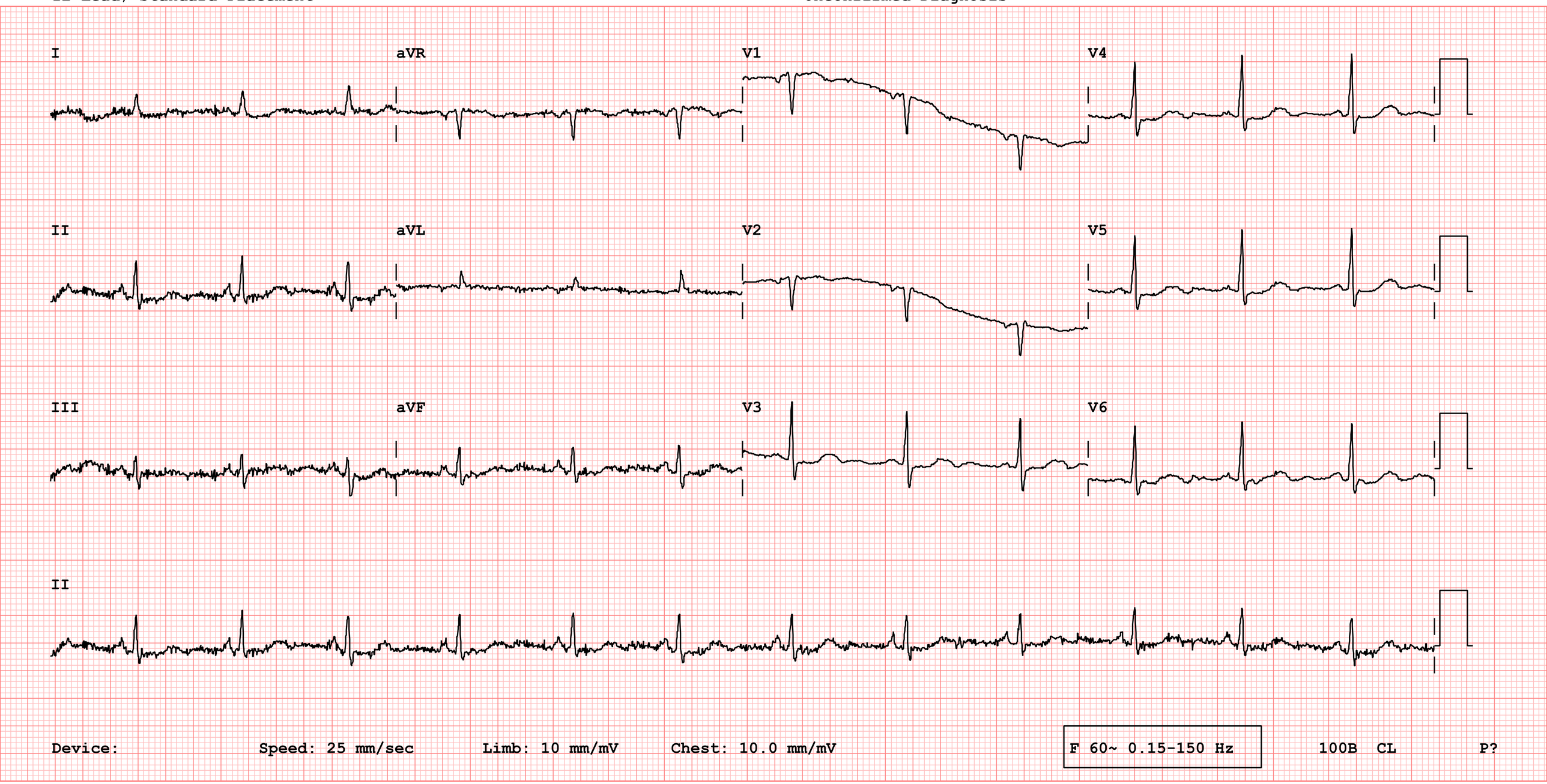
VANGA RAJAMMA 19/12/2024 10:39:56

75 Years Female SRINIVASA HEART CENTRE,HNK,WGL.

Rate	75	. SINUS RHYTHM.....normal P axis, V-rate 50- 99
RR	800	. PROBABLE LEFT ATRIAL ENLARGEMENT.....P >50mS, <-0.10mV V1
PR	151	. ANTEROSEPTAL INFARCT, OLD.....Q >40mS, V1-V2
QRSD	87	. BORDERLINE ST DEPRESSION, ANTEROLATERAL LEADS.....ST <-0.07mV, I aVL V2-V6
QT	394	. BASELINE WANDER IN LEAD(S) V2,V6
QTcB	441	
QTcF	424	
--AXIS--		
P	81	
QRS	17	
T	40	

- ABNORMAL ECG -

12 Lead; Standard Placement Unconfirmed Diagnosis



Device: Speed: 25 mm/sec Limb: 10 mm/mV Chest: 10.0 mm/mV F 60~ 0.15-150 Hz 100B CL P?